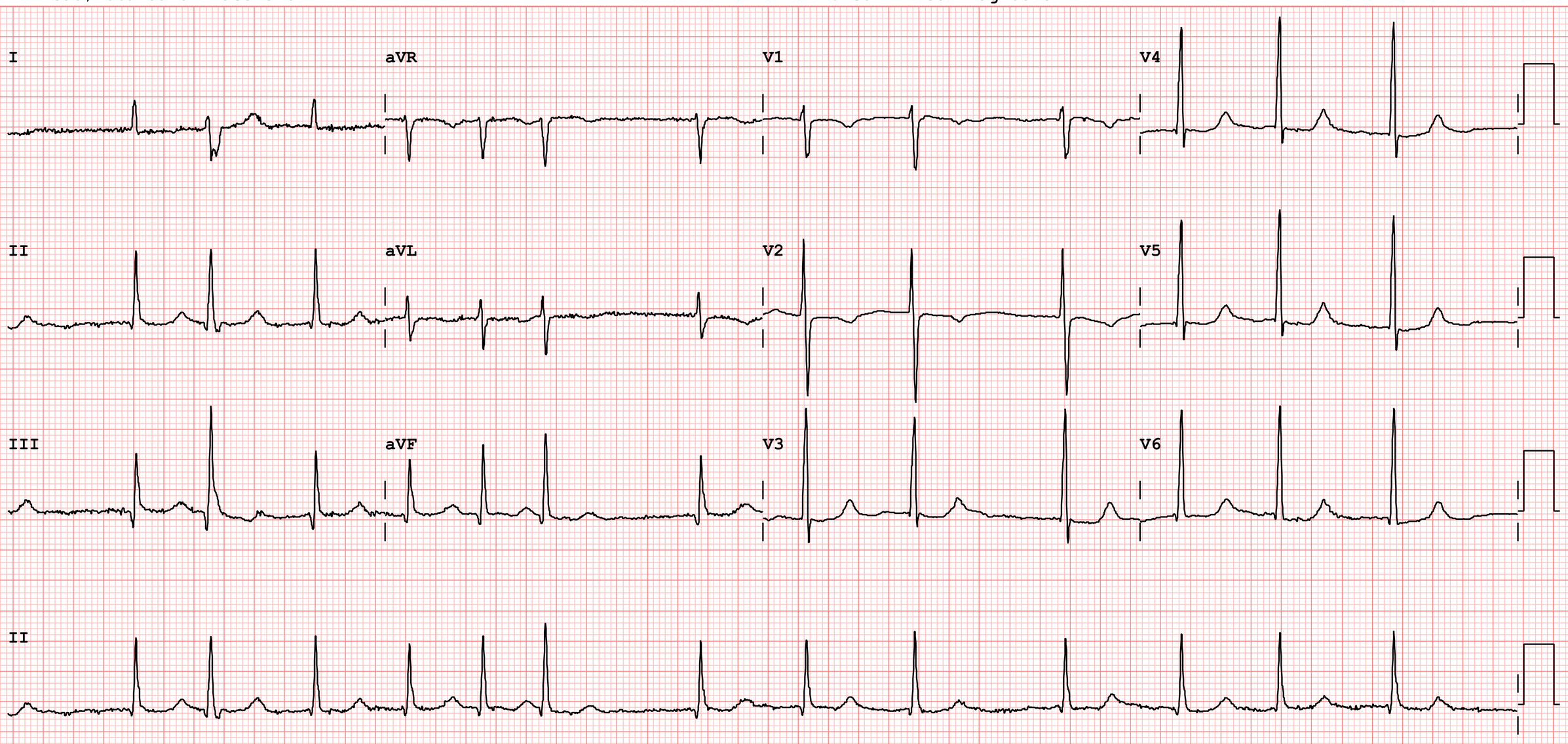
MANDALA PUSHPA 15/12/2020 12:33:37

45 Years Female SRINIVASA HEART CENTRE,HNK,WGL.

Rate	82	. ATRIAL FIBRILLATION	V-rate 60- 96, irreg A-activity
RR	732	. VENTRICULAR PREMATURE COMPLEX	V complex w/ short R-R interval
PR		. ABNORMAL INFERIOR Q WAVES	Qs add to 80 mS in II III aVF
QRSD	91	. BORDERLINE REPOLARIZATION ABNORMALITY	ST dep & abnormal T
QT	414		
QTcB	484		
QTcF	459		
--AXIS--			
P			
QRS	68		
T	87		

- ABNORMAL ECG -

12 Lead; Standard Placement Unconfirmed Diagnosis



Device: Speed: 25 mm/sec Limb: 10 mm/mV Chest: 10.0 mm/mV F 60~ 0.15-150 Hz 100B CL P?